



**PATIENT PRESENTING CLINICAL SIGNS**

Chloe Hill History: Weight loss, lethargy, occasional vomiting.

**SPECIES** Physical Examination: N/A.

Feline Urinalysis: N/A.

CBC: Normal.

**BREED** Serum Biochemistry: Normal, including T4.

DLH Radiographic Findings: N/A.

**SEX**

FS

**AGE**

12 years

**WEIGHT** Normal trigone area, proximal urethra, and iliac blood vessels.

6.6 Normal iliac lymph nodes. Ureters not visualized.

Normal renal size (3.7 cm, right 4.4 cm), with increased echogenic appearance, some loss of cortico-medullary differentiation, and normal capsule and pelvis.

**INTERPRETED BY**

Remo Lobetti, BVSc,  
MMedVet (Med), PhD,  
Dipl. ECVIM

**Urinary System**

N/A.

**Reproductive System**

N/A.

**Adrenal Glands**

Normal shape, position, echogenic appearance, and size. Left 1.23 x 0.5 cm, right 1.46 x 0.36 cm

**Spleen**

Normal size and echogenic appearance. Smooth homogenous parenchyma, smooth curvi-linear capsule, and normal vasculature. No evidence of inflammatory, neoplastic, infarction, or infiltrative changes noted.

**Liver**

Normal size, echogenic appearance, and portal markings. No nodules or masses evident. Full gall bladder containing normal anechoic bile. Normal thickness and appearance of the gall bladder wall. Normal bile duct.

**Gastrointestinal**

Normal appearance of the stomach, duodenum, small intestine, ileo-cecal junction, and colon with no loss of layering, normal wall thickness and peristaltic activity, and no distension of the lumen.

**IMAGING PERFORMED BY**

John Head

**HOSPITAL NAME**

Hamburg Veterinary  
Clinic

**REFERRING VET**

Dr Martens

**INVOICE**

303072

**DATE**

6/28/22



**PATIENT** *Pancreas*

Chloe Hill Enlarged and irregular with a diffuse hypoechoogenic appearance. Hyperechoogenic appearance of the mesentery and fat surrounding the pancreas.

**SPECIES** *Free Abdomen*

Feline No mesenteric lymphadenomegaly.  
No ascites.

**BREED** **ULTRASONOGRAPHIC FINDINGS**

DLH Primary findings:

- SEX**
- Pancreatitis.

FS Secondary findings:

- AGE**
- Age-related renal changes.

12 years

**WEIGHT** **INTERPRETATION OF THE FINDINGS & FURTHER RECOMMENDATIONS**

6.6 The appearance of the pancreas is consistent with pancreatitis.

**INTERPRETED BY** Further assessment would be fPL/PSL assay.

Remo Lobetti, BVSc, MMedVet (Med), PhD, Dipl. ECVIM Management would include fluid therapy as needed, low-fat intestinal diet (via tube feeding if needed), anti-emetics, and opioid and NSAID analgesics.

**IMAGING PERFORMED BY**

John Head

**HOSPITAL NAME**

Hamburg Veterinary  
Clinic

**REFERRING VET**

Dr Martens

**INVOICE**

303072

**DATE**

6/28/22



**PATIENT IMAGES**

Chloe Hill **Pancreas**

**SPECIES**

Feline

**BREED**

DLH

**SEX**

FS

**AGE**

12 years

**WEIGHT**

6.6



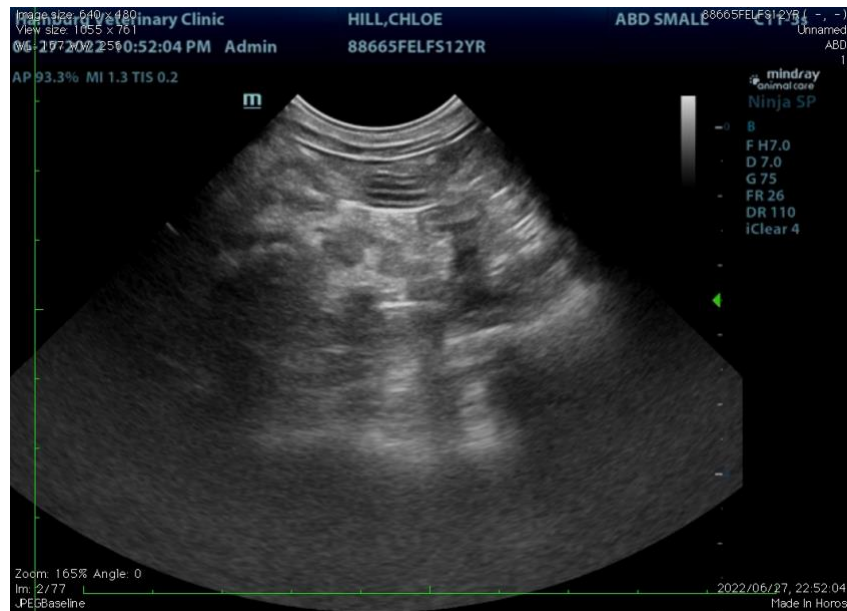

**INTERPRETED BY**

Remo Lobetti, BVSc,  
MMedVet (Med), PhD,  
Dipl. ECVIM

**The information and recommendations provided are based on the images presented by the referring veterinarian. No evaluation can be communicated regarding pathology that was not visible in the image/video clips provided.**

**IMAGING PERFORMED BY**

John Head

Thank you for this referral. If the clinical or image interpretation does not parallel your findings or if I can be of any further assistance, please contact me.

**HOSPITAL NAME**

Hamburg Veterinary  
Clinic

**Remo Lobetti, BVSc, MMedVet (Med), PhD, Dipl. ECVIM (Internal Medicine)**  
[rlobetti@mweb.co.za](mailto:rlobetti@mweb.co.za)

**REFERRING VET**

Dr Martens

**INVOICE**

303072

**DATE**

6/28/22